Federal State Budgetary Educational Institution of Higher Education "Privolzhsky Research Medical University" Ministry of Health of the Russian Federation

BANK OF ASSESSMENT TOOLS FOR DISCIPLINE

«HISTOLOGY, EMBRYOLOGY, CYTOLOGY – HISTOLOGY OF THE ORAL CAVITY»

Training program (specialty): **31.05.03 DENTISTRY**

Department: HISTOLOGY WITH CYTOLOGY AND EMBRYOLOGY

Mode of study **FULL-TIME**

Nizhniy Novgorod 2021

1. Bank of assessment tools for the current monitoring of academic performance, midterm assessment of students in the discipline "Histology, embryology, cytology - histology of the oral cavity"

This Bank of Assessment Tools (BAT) for the discipline "Histology, embryology, cytology - histology of the oral cavity" is an integral appendix to the working program of the discipline ""Histology, embryology, cytology - histology of the oral cavity". All the details of the approval submitted in the WPD for this discipline apply to this BAT.

(Banks of assessment tools allow us to evaluate the achievement of the planned results stated in the educational program.

Assessment tools are a bank of control tasks, as well as a description of forms and procedures designed to determine the quality of mastering study material by students.)

2. List of assessment tools

The following assessment tools are used to determine the quality of mastering the academic material by students in the discipline/ practice:

No.	Assessment tool	Brief description of the assessment tool	Presentation of the assessment tool in the BAT
	Test № 1 section "Cytology" and "Human Embryology"	A system of standardized tasks that allows you to automate the procedure of measuring the level of knowledge and skills of a student	Bank of test tasks
1	Test № 2 section "General histology"		
	Test № 3 section "Special histology - 1"		
	Test № 4 section "Special histology - 2"		
2	Individual survey	A control tool that allows you to assess the degree of comprehension of the material	List of questions
3	Diagnostics of histological preparations obtained light microscopy	A tool of verifying the ability to present the study material on a topic, section or sections of a discipline, organized as a practice class in the form of an interview between a teacher and students.	Histological preparations on topics/sections of the discipline
4	Electron (protocols) workbook	A didactic complex designed for independent work of the student and allowing to assess the level of mastering study materials	Workbook sample
5	Diagnosis of electron micrographs of histological structures	A tool of verifying the ability to present the study material on a topic, section or sections of a discipline, organized as a practice class in the form of an interview between a teacher and students.	Electron micrographs of histological structures on topics/sections of the discipline
6	Interview	A tool of control organized as a special conversation between the teacher and the student on topics related to the discipline being studied, and designed to clarify the amount of knowledge of the student on a specific section,	Questions on topics/sections of the discipline

top	ic, problem, etc.	

3. A list of competencies indicating the stages of their formation in the process of mastering the educational program and the types of evaluation tools

mustering the cudeutiona	n program a	nd the types of evaluation tools	
Code and formulation of competence*	Stage of competence formation	Controlled sections of the discipline	Assessment tools
UC-6 Able to identify and implement the priorities of their own activities and ways to improve them based on self-assessment and lifelong learning GPC-8 Able to use basic physico- chemical, mathematical and natural science concepts and methods in solving professional problems GPC-9 Able to assess morphofunctional, physiological conditions and pathological processes in the human body to solve professional problems	Current control	Section 1 "Cytology and Human Embryology"	Computer testing (the variant is formed by the method of random sampling); Individual survey; Diagnostics of histological preparations obtained light microscopy; Diagnosis of electron micrographs of histological structures;
UC-6 Able to identify and implement the priorities of their own activities and ways to improve them based on self-assessment and lifelong learning GPC-8 Able to use basic physico- chemical, mathematical and natural science concepts and methods in solving professional problems GPC-9 Able to assess morphofunctional, physiological conditions and pathological processes in the human body to solve professional problems	Current control	Section 2 "General histology"	Computer testing (the variant is formed by the method of random sampling); Individual survey; Diagnostics of histological preparations obtained light microscopy; Diagnosis of electron micrographs of histological structures;
UC-6 Able to identify and implement	Current control	Section 3 "Special histology - 1"	Computer testing (the variant is formed by the

the priorities of their own activities and ways to improve them based on self- assessment and lifelong learning GPC-8 Able to use basic physico- chemical, mathematical and natural science concepts and methods in solving professional problems GPC-9 Able to assess morphofunctional, physiological conditions and pathological processes in the human body to solve professional problems			method of random sampling); Individual survey; Diagnostics of histological preparations obtained light microscopy; Diagnosis of electron micrographs of histological structures;
UC-6 Able to identify and implement the priorities of their own activities and ways to improve them based on self- assessment and lifelong learning GPC-8 Able to use basic physico- chemical, mathematical and natural science concepts and methods in solving professional problems GPC-9 Able to assess morphofunctional, physiological conditions and pathological processes in the human body to solve professional problems	Current control	Section 4 "Special histology - 2"	Computer testing (the variant is formed by the method of random sampling); Individual survey; Diagnostics of histological preparations obtained light microscopy; Diagnosis of electron micrographs of histological structures;
UC-6 GPC-8 GPC-9	Mid-term	Section 1 "Cytology and Human Embryology" Section 2 "General histology" Section 3 "Special histology - 1" Section 4 "Special histology - 2"	Computer testing (the variant is formed by the method of random sampling); Diagnostics of histological preparations obtained light microscopy; Diagnosis of electron micrographs of histological structures; Interview.

*- not provided for postgraduate programs

4. THE CONTENT OF THE ASSESSMENT TOOLS OF ENTRY, CURRENT CONTROL

Current control is carried out by the discipline teacher when conducting classes in the form of: assessment tool 1, assessment tool 2, assessment tool 3, assessment tool 4, assessment tool 5.

Assessment tool 1 "Cytology and Human Embryology"

- 1) Test tasks
- 2) Individual survey
- 3) Histological preparations on topics/sections of the discipline
- 4) Workbook sample
- 5) Electron microphotographs of histological structures by topics/sections of the discipline Assessment tool 2 "General histology"
- 1) Test tasks
- 2) Individual survey
- 3) Histological preparations on topics/sections of the discipline
- 4) Workbook sample
- 5) Electron microphotographs of histological structures by topics/sections of the discipline Assessment tool 3 "Special histology - 1"
- 1) Test tasks
- 2) Individual survey
- 3) Histological preparations on topics/sections of the discipline
- 4) Workbook sample
- 5) Electron microphotographs of histological structures by topics/sections of the discipline Assessment tool 4 "Special histology - 2"
- 1) Test tasks
- 2) Individual survey
- 3) Histological preparations on topics/sections of the discipline
- 4) Workbook sample
- 5) Electron microphotographs of histological structures by topics/sections of the discipline

4.1. Tasks for the assessment of competence: UC-6, GPC-8, GPC-9

The bank of assessment tools for conducting current control of students is presented on the Educational Portal of the PRIMUM:

- Test № 1 <u>https://sdo.pimunn.net/mod/quiz/view.php?id=174668</u>
- Test № 2 <u>https://sdo.pimunn.net/mod/quiz/view.php?id=174724</u>
- Test № 3 <u>https://sdo.pimunn.net/mod/quiz/view.php?id=188234</u>
- Test № 4 <u>https://sdo.pimunn.net/mod/quiz/view.php?id=157572</u>

4.2. Individual survey for the assessment of competence: UC-6, GPC-8, GPC-9

Section 1 "Cytology and Human Embryology"

- 1) Subject and objectives of the course of histology with cytology and embryology. Significance for medicine. Levels of organization of the human body. Methods of histological examination.
- 2) Cell. Intercellular substance. Cytoplasm. Organelles, inclusions, hyaloplasm. Biological membrane. Cell membrane, structure and significance. Microvilli. Cilia. Intercellular connections.
- 3) Organelles, classification, structure, meaning. Inclusions, classification, structure, meaning.
- 4) Cell nucleus compartments. Chromatin: euchromatin, heterochromatin, differences in appearance and function, chromosomes. Nuclear envelope: structural and functional characteristics. Nuclear skeleton. Nuclear pores. Nucleolus: composition and function
- 5) Cell cycle: sequence and significance. Mitosis: phases and results.
- 6) Fertilization and its results. Cleavage and its results. Gastrulation: phases and results.
- 7) The basic germs of embryo and their derivatives
- 8) Histogenesis and organogenesis and their results Section 2 "General histology"
- 1) Classification of epithelia. The basement membrane. Intercellular junctions of epithelial cells.

2) Classification of connective tissues, criteria for differentiation. Cell composition of the connective tissues proper. Fibroblasts, Macrophages, Adipose cells, Mast cells, Plasma cells, Adventitial cells - structural and functional characteristics

3) Red blood cells: morphological and functional characteristics, structural variants, life span. Platelets: morphological and functional characteristics, life span. White blood cells: classification, morphological and functional characteristics of varieties, life span. A complete blood count (CBC).

4) Reticular tissue: morphological and functional characteristics, localization in the human body.

5) Types of adipose tissue, especially their structure, function, localization.

6) General characteristics and features of hyaline, elastic and fibrous cartilage. Origin, composition and role of intercellular substance of cartilage tissue. Features of the structure of mature and young cartilage tissue. Structure and function of the perichondrium. Growth and regeneration of cartilage.

7) General characteristics and features of lamellar and nonlamellar bone tissue. Bone cells, their varieties and origin. The structure and functions of osteoblasts and osteocytes. Features of the structure and function of osteoclast. The concept of osteon. Origin, composition and role of extracellular matix of the bone tissue. Structure and function of the periosteum.

8) Classification of muscle tissue. The structure of striated muscle fiber. The concept of symplast. Structural organization of the sarcomere. The structure of cardiac muscle tissue. Structural features of a typical cardiomyocyte. Features of the structure and function of smooth muscle tissue. Structural features of a smooth myocyte.

9) Structural elements of nervous tissue. Fundamental features of the structure and function of nerve cells. Classification of neurons. Neuroglia cells, their classification and functions.

Section 3 "Special histology - 1"

1) Nerves: organic composition. The tissue elements of the nerve trunk. Functional types of nerve fibers. Connective tissue stroma of the nerves.

2) Craniospinal ganglia: structural and functional characteristics.

3) The spinal cord. Gray matter: tissue elements, types of neurons. White matter.

4) The cerebellar cortex. Gray and white matter. Cortex: layers, tissue elements.

5) Eye. Outer (fibrous) membrane of the eye. Features of the structure and function of the sclera and cornea of the eye. Retina: neural organization.

6) The organ of hearing. Cellular composition and characteristic structures.

7) General classification of vessels. Features of the structure and functioning of different types of blood vessels. Features of the structure of the lymphatic vessels. Vessels of the microcirculatory bed, their role in the blood supply to organs.

8) A heart. Sources of development. Endocardial and epicardia layers. Membranes, tissue and cellular composition. Types of cardiomyocytes.

9) Skin. Classification. Structural and functional characteristics of parts and layers; features of their structure and blood supply. The cellular composition of the epidermis. The structure of the hair root. Skin glands.

10) Respiratory organs. Airways. Trachea. The lung. Features of the structure of various portions of the bronchial tree. Cellular composition of the respiratory epithelium. Characteristics of the structural elements of the alveolar wall.

11) Classification of lymphocytes. The lymph node: structure and functional significance. Participation in the formation of T- and B-lymphocytes. Sinuses of the lymph node. A Ring of lymphatic tissue at the entrance of the oropharynx. The structure of the palatine tonsil.

12) Pituitary gland: structure. Morphological and functional characteristics of the cellular composition. Cellular composition. Hormones.

13) The thyroid gland. Structure: tissue and cellular composition, follicular and parafollicular cells. Hormones.

14) The adrenal glands. Structural and functional features of the parts and zones distinguished in the organ. The cellular structure of the cortex and medulla.

Section 4 "Special histology - 2"

1) Tooth structure: parts and tissues. Tooth development: sources and stages. Tooth tissues. Development of dentin. Histogenesis of enamel.

- 2) The oral cavity. Types of mucous membranes of the oral cavity. Structural and functional characteristics and age peculiarities.
- 3) Language: structure, features of the dorsal and ventral surfaces.
- 4) Lip: features of the structure of different portions.
- 5) Soft and hard palate, gum: tissue and cellular composition.
- 6) Esophagus: the structure of the wall, its features throughout the organ and in the area of the esophagus transition to the stomach.
- 7) Stomach. Features of the structure of different portions, in the area of the transition of the esophagus to the stomach. Gastric epithelium: structure and function. Cancer of the stomach: types, structure, cellular composition, function.
- 8) Small intestine wall: tunics, layers, intestinal villi and crypts. Cell composition and histophysiology of the intestinal epithelium. Parietal digestion and absorption of nutrients. Tissue and cellular composition.
- 9) Large intestine: tunics, their tissue and cellular characteristics. The characteristic features of the structure of the colon.
- 10) Appendix. Tunics and layers. Their tissue and cellular characteristics. The specificity of the structure and significance of the organ.
- 11) Salivary glands. Large salivary glands. The principles of the structure. The similarity and structural features of various salivary glands. Characteristics of the cellular composition of the terminal sections and excretory ducts.
- 12) Pancreas. General plan of the structure. Exocrine part: acinus, excretory ducts, enzymes. Endocrine part characteristics of the islets of Langerhans, hormones.
- 13) Liver. The principles of the structure. The similarity and structural features of various liver.
- 14) Gallbladder. General plan of the structure.

4.3. Histological preparations by topics/sections of the discipline "Histology, embryology, cytology - histology of the oral cavity": UC-6, GPC-8, GPC-9

Section 1 "Cytology and Human Embryology"

- 1. Preparation 18. Multipolar nerve cell (cross section of the spinal cord)
- 2. Preparation 7. Multinucleated protoplasm (striated muscle fibers of the tongue)
- 3. Preparation 8. Intercellular substance of elastic cartilage (cross section of the auricle)
- 4. Preparation 14. Lipid inclusions in hepatocytes
- 5. Preparation 15. Glycogen particles in hepatocytes
- 6. Preparation 16. Secretory granules in skin cells
- 7. Preparation 17. Pigment granules
- 8. Preparation 22. Interphase nucleus
- 9. Preparation 27. Mitosis (in the onion root cells) Section 2 "General histology"
- 1. Preparation 39(dem). Primitive streak
- 2. Preparation 40. Original derivatives of germ layers
- 3. Preparation 41. The latest gastrula
- 4. Preparation 42(dem). Segmentation of medial mesoderm to somites and brain vesicles formation (total preparation of bird embryo)
- 5. Preparation 139. Simple Squamous and Simple Columnar epithelia
- 6. Preparation 44. Simple Cuboidal epithelium
- 7. Preparation 47. Pseudostratified columnar ciliated epithelium
- 8. Preparation 48. Stratified Squamous nonkeratinized epithelium
- 9. Preparation 50. Transitional epithelium
- 10. Preparation 54(dem). Mesenchyme
- 11. Preparation 24. Blood smear
- 12. Preparation 64(dem). Reticular tissue
- 13. Preparation 60. Loose connective tissue
- 14. Preparation 58. Dense regular connective tissue (transection of tendon)
- 15. Preparation 62. White adipose tissue

- 16. Preparation 65. Hyaline cartilage
- 17. Preparation 8. Elastic cartilage
- 18. Preparation 66(dem). Fibrous cartilage
- 19. Preparation 68. Lamellar bone tissue
- 20. Preparation 69. Intramembranous bone formation
- 21. Preparation 70. Endochondral bone formation
- 22. Preparation 71. Smooth muscle tissue
- 23. Preparation 72. Skeletal muscle tissue
- 24. Preparation 73. Cardiac muscle tissue
- 25. Preparation 18(dem). Multipolar neuron
- 26. Preparation 74. Pseudounipolar neuron
- 27. Preparation 78(dem). Unmyelinated nerve fibers (isolated)
- 28. Preparation 79. Myelinated nerve fibers (isolated) Section 3 "Special histology - 1"
- 1. Preparation 80. Nerve trunk
- 2. Preparation 114. Dorsal root ganglion (or spinal ganglion)
- 3. Preparation 115. Spinal cord
- 4. Preparation 117. Cerebellar cortex
- 5. Preparation 119. Cornea
- 6. Preparation 121. Posterior wall of the eyeball
- 7. Preparation 123. Organ of Corti
- 8. Preparation 100. Microcirculatory bed
- 9. Preparation 101. Muscular artery
- 10. Preparation 102. Muscular vein
- 11. Preparation 106. Heart wall
- 12. Preparation 124. Thick skin
- 13. Preparation 125. Thin skin
- 14. Preparation 156. Trachea
- 15. Preparation 157. Pulmonary tissue
- 16. Preparation 110(dem). Red bone marrow (section)
- 17. Preparation 108. Lymph node
- 18. Preparation 109. Spleen
- 19. Preparation 131. Palatine tonsil
- 20. Preparation 159. Pituitary gland (Hypophysis)
- 21. Preparation 160. Thyroid gland
- 22. Preparation 163. Suprarenal gland (Adrenal gland) Section 4 "Special histology - 2"
- 1. Preparation 133-a. Longitudinal section of a decalcified tooth
- 2. Preparation 133-b. Tooth section (longitudinal)
- 3. Preparation 134. Tooth development early stage
- 4. Preparation 135. Tooth development late stage
- 5. Preparation 127. Lip (sagittal section)
- 6. Preparation 185. Gum (or Gingiva)
- 7. Preparation 186(dem). Cheek (mucous, upper zone)
- 8. Preparation 128. Tongue (sagittal section of the anterior part)
- 9. Preparation 183. Hard palate
- 10. Preparation 184. Soft palate
- 11. Preparation 136. Esophagus
- 12. Preparation 138. Stomach (fundic region)
- 13. Preparation 141. Duodenum
- 14. Preparation 143. Jejunum
- 15. Preparation 144. Large intestine
- 16. Preparation 145. Appendix

- 17. Preparation 146. Parotid gland
- 18. Preparation 147. Submandibular gland
- 19. Preparation 148. Pancreas
- 20. Preparation 150. Human liver
- 21. Preparation 149. Gallbladder

4.4. Workbook sample on topics/sections of the discipline "Histology, embryology, cytology - histology of the oral cavity": UC-6, GPC-8, GPC-9

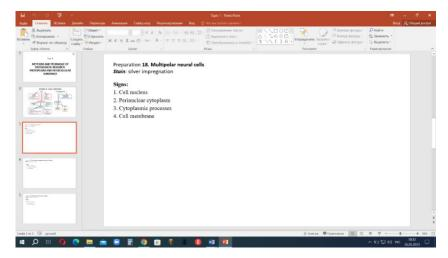

4.5. Electron microphotographs of histological structures by topics/sections of the discipline "Histology, embryology, cytology - histology of the oral cavity": UC-6, GPC-8, GPC-9

aisc	pline "Histology, embryology, cytology - histology of the oral cavity": UC-6, GPC-8, GPC-9
1.	Cell membrane and a glycocalyx (electron micrograph x 200,000)
2.	Electron micrograph of agranular (or smooth) endoplasmic reticulum (1) and granular (or rough) endoplasmic reticulum (2)
3.	Electron micrograph (x 200,000) of a mitochondrion (1) with the cristae (C) 2 – granular (or rough) endoplasmic reticulum
4.	Lysosomes (A – electron micrograph x 27,000; B – electron micrograph x 60,000)
5.	Golgi apparatus(electron micrograph x 55,000)
6.	Microtubules in longitudinal profile
7.	Parent and daughter centrioles in a fibroblast (electron micrograph x 90,000)
8.	Cytoplasmic inclusions and organelles of a hepatocyte (electron micrograph x 17000)
9.	Intercellular junctions
10.	Microvilli with glycocalyx on the apical surface of an absorptive cell (electron micrograph x 100,000)
	Cilia of epithelial cell
11.	A. Longitudinal section of the apical part of a cell (electron micrograph x 36,000)
	B. Cross sections of cilia (electron micrograph x 88,000)
12.	Numerous pinocytotic vesicles (arrows) withing the cytoplasm of simple squamouse epithelium
12.	(endothelium) of a blood vessel (electron micrograph x 60,000)
	Active (phagocytic) macrophage obtained from the peritoneum of a rat which had previously been
13.	injected with latex particles; a number of particles have been engulfed by the cell (electron micrograph x 11,600)
14.	Cell nucleus (electron micrograph x 16,762)
15.	Nuclear (or fibrous) laminaof an ovocyte(scanning electron micrograph x16,762)
16.	Metaphase of mitosis in mammary gland cell (electron micrograph x 15,000)
17.	Telophase of mitosis in a spermatogonium demonstrating the forming midbody or cytokinesis
	Spermatozoon
10	a). Head (longitudinal section, electron micrograph x 14,000)
18.	b) Neck, middle piece and principal piece (longitudinal section, electron micrograph x 17,000)
	c) Middle piece (cross section, electron micrograph x 48,000)
19.	Primordial ovarian follicle (electron micrograph x 6,200)
20.	Fertilization (scanning electron micrograph x 5,700)
21.	Numerous pinocytotic vesicles (arrows) withing the cytoplasm of the simple squamouse epithelium

	(endothelium) of a blood vessel (electron micrograph x60,000)
~~	Simple columnar epithelium (absorptive cells and goblet cell in the intestinal epithelium).
22.	Electron micrograph x6,0000
	Pseudostratified (respiratory) epithelium
23.	A. Three main cell types of the respiratory epithelium (electron micrograph x 1,800)
	B. Luminal surface of the trachea (scanning electron micrograph x 1,200)
2.4	Active macrophage obtained from the peritoneum of a rat which had previously been injected with latex
24.	particles; a number of particles have been engulfed by the cell (electron micrograph x11,600)
25.	Fibroblast (electron micrograph x12,000)
26.	Mast cell (electron micrograph x10,000)
27.	Plasma cell (electron micrograph x10,000)
	Adipocytes (fat cells)
28.	a. Adipocytes of white fat (unilocular fat cells) in various stages of maturation
	b. Adipocyte of brown fat (multilocular fat cell)
	Erythrocytes and thrombocytes of blood (light and electron micrographs)
	a) R – reticulocytes of blood among mature erythrocytes (cresyl blue&eosin x1,200)
29.	b) Erythrocytes (electron micrograph x16000):
	c) Thrombocytes among erythrocytes (Giemsa x1,600)
	d) Thrombocytes (electron micrograph x22,500):
30.	Leukocytes of blood (scheme of the ultrastructural organization)
31.	Young chondrocyte (electron micrograph x16,000)
32.	Osteogenic cells (electron micrograph x2,500)
33.	The different functional states of an osteocyte (electron micrograph x25,000)
34.	Electron micrograph of an osteoclast
35.	Skeletal muscle fiber (electron micrograph x33,000)
36.	Interrelations between thin and thick myofilaments (electron micrograph x900,000)
<u>37.</u>	Intercalated disc between cardiac myocytes (electron micrograph x31,000)
<u>38.</u>	Smooth myocyte in cross section (electron micrograph x 34,000)
<u>39.</u>	Unmyelinated nerve fibers
<u>40.</u>	Myelinated nerve fibers
40.	A. Splenic sinus and cords of reticular cells (scanning electron micrograph x 4,400)
41.	 B. Splenic sinus (scanning electron micrograph x 5,300)
42.	Corneal stroma (electron micrograph x 16,700)
72.	Photoreceptor cells of the retina
43.	a. Portion of the inner and outer segments of rod-cell of the retina (electron micrograph x 32,000)
45.	b. Portion of the inner and outer segments of cone-cell of the retina (electron micrograph x 32,000)
	Hair cells of the organ of Corti
44.	A. Stereocilia on the apical surfaces of the cochlear hair cells (scanning electrone micrograph x 3,250)
44.	 B. Outer hair cells (transmission electron micrograph x 6,300)
45.	Intercalated disc between cardiac myocytes (electron micrograph x 31,000)
4 <u>5.</u> 46.	Comatic or continuous hemocapillary (electron micrograph x 12,000)
40.	Pericytes on the outer surface of hemocapillary (scanning electrone micrograph x 5,000)
47	
47.	Sinusoidal capillary of the liver (electron micrograph)
48.	Thin skin (electron micrograph x 8,000)
	Stratum spinosum and stratum granulosum of the thin skin
49.	a. Stratum spinosum and stratum granulosum (electron micrograph x 15,000)
	b. Stratum spinosum (electron micrograph x 58,000)
50.	Olfactory epithelium (electron micrograph x 8,260)
_	Respiratory epithelium
51.	A. Three main cell types of the respiratory epithelium (electron micrograph x 1,800)
	B. Luminal surface of the trachea (scanning electron micrograph x 1,200)
52.	The wall of a terminal bronchiole (electron micrograph)
53.	Air-blood barrier (electron micrograph x 33,000)
54.	Type II pneumocyte protruding into alveolar lumen (electron micrograph x 30,000)
55.	Alveolar brush cell (electron micrograph)
56.	Hassall's corpuscle (electron micrograph x 5000)
57.	A. Splenic sinus and cords of reticular cells (scanning electron micrograph x 4,400)
	B. Splenic sinus (scanning electron micrograph x 5,300)

58.	Thyroid follicle (electron micrograph x 6,800)
	Odontoblast and dentin in the developing tooth
59.	A. Odontoblast layer is identified by a brace; dentinal tubules are indicated by arrows (electron
39.	micrograph x 3,416)
	B. Cytoplasmic process of a young odontoblast (electron micrograph x 34,000)
60.	Structure of young enamel (electron micrograph x 60,000
61.	Taste bud. (Diagram) Electron micrograph. × 17500
62.	Surface-lining cell from the body of a stomach (electron micrograph x 11632)
63.	Chief cell withing a fundic gland of stomach (electron micrograph x 11837)
64.	Parietal cell withing a fundic gland of stomach (electron micrograph x 9600)
65.	Mucous neck cell withing a fundic gland of stomach (electron micrograph x 11000)
66.	Enteroendocrine cell within a fundic gland of stomach (electron micrograph x 11000)
67.	Small intestine enterocytes A. (Electronic micrograph x 4540) B. (Electronic micrograph x 22000)
68.	Part of the pancreatic acinus (Electronic micrograph x 8500)
69.	Human liver tissue (electron micrograph)
70.	Gallbladder epithelium (electron micrograph x 29,000)
	Bile and sinusoidal capillaries of a liver (electron micrograph)
	A. Low-power scanning electron micrograph from a liver showing a sinusoid (asterisk) and bile
71.	canaliculi between hepatocytes (arrows).
	B. High-power scanning electron micrograph from a liver showing numerous microvilli within the bile
	canaliculus (arrow).

5. THE CONTENT OF THE ASSESSMENT TOOLS OF MID-TERM ASSESSMENT Mid-term assessment is carried out in the **form of exam**.

The bank of assessment tools for mid-term of students is presented on the Educational Portal of the PRIMUM: <u>https://sdo.pimunn.net/mod/quiz/view.php?id=2675</u>

5.1. The list of control tasks and other materials necessary for the assessment of knowledge, skills and work experience

Test tasks	Competence code (according to the WPD)
 THE SPECIFIC TERM TO SIGN SO-CALLED ABILITY "ACIDE- LOVING": acidophilia chromophilia chromophobia basophilia neutrophilia 	UC-6, GPC-8, GPC-9
 THE SPECIFIC TERM TO SIGN WEAK AFFINITY FOR BOTH ACID AND BASIC DYES: acidophilia chromophilia chromophobia basophilia neutrophilia 	

· · ·	CONSTANT ESSENTIAL CYTOPLASMIC PARTICLES: organelles inclusion fibrils cisternae granules	
1) 2) 3) 4)	NONMEMBRANOUSE ORGANELLES: ribosomes microtubules cytoplasmic filaments centrosome lisosomes	
1) 2) 3) 4)	CELL ORGANELLE, RESPONSIBLE FOR MACROERGIC MOLECULES SYNTHESIS: granular endoplasmic reticulum lisosomes mitochondrion ribosomes agranular endoplasmic reticulum	
	CYTOPLASMIC INCLUSION THAT HAS ITS OWN COLOR: secretory excretory trophic pigment metabolic	
7. 1) 2) 3) 4) 5)	TYPES OF NUCLEAR CHROMATIN: euchromatin heterochromatin sex chromatin basophilic substance chromatophilic substance	
8. 1) 2) 3) 4) 5)	DOUBLE SET OF CHROMOSOMES (IN HUMANS 46): haploid diploid tetraploid polyploid triploid	
1) 2) 3) 4)	PERIOD OF THE CELL LIFE, INCLUDING INTERPHASE AND MITOSIS: cell cycle biological cycle determination differentiation regeneration	
10. 1) 2) 3) 4) 5)	PERIODS OF INTERPHASE: G1-period (postmitotic, presynthetic) M-period G2-period (premitotic, postsynthetic) S-period (synthetic) X period	

1) 2) 3) 4)	STRUCTURE CONNECTING EPITHELIUM TO CONNECTIVE TISSUE: basement membrane cytolemma plasma membrane amorphous substance glycocalyx
1) 2) 3) 4)	TYPES OF COVERING EPITHELIA BY NUMBER OF LAYERS: simple pseudostratified intermediate stratified transitional
1) 2) 3) 4)	VARIETIES OF STRATIFIED SQUAMOUS EPITHELIUM: nonkeratinized transitional pseudostratified desquamated keratinized
1) 2) 3) 4)	TYPES OF CONNECTIVE TISSUE PROPER DEPENDING ON THE PREDOMINANCE OF FIBERS OR AMORPHOUS MATERIALS: loose dense regular irregular fibrous
1) 2) 3) 4)	THE MAIN TYPE OF CELLS OF LOOSE CONNECTIVE TISSUE, SYNTHESIZING ITS INTERCELLULAR MATRIX: plasma cells macrophages adventitial cells fibroblasts mast cells
1) 2) 3) 4)	BLOOD CELL – PRECURSOR TO MACROPHAGE: lymphocyte monocyte neutrophil the eosinophil basophil
1) 2) 3) 4)	RESIDENT CONNECTIVE TISSUE CELLS THAT PRODUCE HISTAMINE AND HEPARIN: plasma cells macrophages adventitial cells fibroblasts mast cells
1) 2) 3)	RESIDENT CONNECTIVE TISSUE CELLS (EFFECTOR IMMUNOCYTES) DERIVED FROM B-LYMPHOCYTES: adventitial cells macrophages plasma cells fibroblasts

		-
5)	mast cells	
1) 2) 3) 4)	THE MAIN TYPES OF CONNECTIVE TISSUE FIBERS: collagen reticular elastic ossein fibrin	
1) 2) 3) 4)	MAIN GROUPS OF FORMED ELEMENTS OF BLOOD: red blood cells leukocytes reticulocytes platelets lymphocytes	
1) 2) 3) 4)	THE TYPES OF WBC DEPENDING ON THE PRESENCE OR ABSENCE OF SPECIFIC GRANULES: granulocytes agranulocytes neutrophilic basophilic eosinophilic	
1) 2) 3)	MAIN TYPES OF ADIPOSE TISSUE: white yellow red subcutaneous brown	
1) 2) 3) 4)	ALTERNATIVE TYPES OF MUSCLE TISSUE BASED ON OPTICAL HOMOGENEITY OF THEIR CYTOPLASM: contractile smooth striated cardiac visceral	
1) 2) 3) 4)	MAJOR PROTEIN FILAMENTS OF MYOFIBRILS: actin myosin tropomiozin troponin intercalated	
1) 2) 3) 4)	PARTS OF THE NEURON CAN FORM SYNAPTIC CONTACTS: axon dendrite neuron body spines nucleus	
1) 2) 3) 4)	LAYERS OF THE CORNEA: anterior epithelium anterior limiting membrane corneal stroma posterior limiting membrane posterior endothelium	

 27. TUNICS OF THE MAIN BLOOD VESSELS: 1) serosa 2) intima 3) media 4) adventitia 5) mucosa 28. CLASSIFICATION OF HEMOCAPILLARIES: 1) endothelial 2) somatic 3) fenestrated 	
 4) sinusoidal 5) lymphatic 29. TUNICS OF THE HEART WALL: pericardium endocardium myocardium epicardium conducting system 	
 30. PART OF TOOTH DEVELOPMENT AT EARLY STAGE OF DEVELOPMENT: 1) enamel organ 2) osteogenic elements 3) dental papilla 4) blastema 5) dental sac 	
 31. THE CELLS FORMING THE ENAMEL: 1) odontoblasts (dentinoblasts) 2) inner cells of the enamel organ 3) enameloblasts (ameloblasts) 4) intermediate cells of enamel organ 5) outer cells of the enamel organ 	
 32. DENTIN GENERATING CELLS: 1) odontoblasts (dentinoblasts) 2) pulpous cells 3) cementocytes 4) enameloblasts (ameloblasts) 5) fibroblasts 	
 33. HARD TISSUES OF THE TOOTH: 1) cementum 2) periodontal (dental) ligament 3) enamel 4) dentine 5) dental pulp 	
 34. HARD TISSUES OF THE TOOTH: 1) cementum 2) periodontal (dental) ligament 3) enamel 4) dentine 5) dental pulp 	
35. MUCOSAL LAYERS OF THE ESOPHAGUS:1) epithelial	

 2) subepithelial 3) lamina propria 	
4) muscular plate	
5) glandular	
36. TUNICS OF THE STOMACH WALL:	
 mucosa submucosa 	
3) muscularis	
4) propria	
5) serosa	
37. FINGER-LIKE PROJECTIONS OF THE INTESTINAL MUCOSA:	
 villi crypts 	
3) papillae	
4) wrinkles	
5) outgrowths	
38. SIMPLE TUBULAR GLAND IN THE INTESTINAL MUCOSA:	
 Pits crypts 	
3) deepenings	
4) folds	
5) invaginations	
39. STRUCTURAL ELEMENTS OF THE INTESTINAL VILLI:	
 intestinal epithelium loose connective tissue 	
3) hemocapillaries	
4) lymphatic capillaries	
5) smooth myocytes	
40. THE INDICATIVE FEATURE OF THE DUODENAL SUBMUCOSA:	
 nervous plexus glands 	
3) blood vessels	
4) loose connective tissue	
5) lymphatic nodules	
41. FIGURATIVELY CALLED "INTESTINAL TONSIL: {	
 tonsils adenoids 	
3) appendix	
4) peyer's patches	
5) gut associated lymphatic tissue	
42. INTRALOBULAR DUCTS OF THE PAROTID GLAND:	
 intercalated duct striated duct 	
3) convoluted	
4) straight	
5) collecting	
43. CELLS OF TERMINAL DIVISIONS IN THE PAROTID SALIVARY GLANDS:	
1) serocytes	
2) mucocytes	
3) myoepithelial cells	

4) endocrine5) regenerative	
 44. CELLS OF TERMINAL DIVISIONS IN MIXED SALIVARY GLANDS: 1) serocytes 2) mucocytes 3) myoepithelial cells 4) endocrine 5) regenerative 	
 45. WALL OF THE BILE CANALICULUS: 1) endothelium 2) the basement membrane 3) the pericytes 4) hepatocytes 5) epithelium 	
 46. CHARACTERISTIC TYPE OF THE HEPATIC HEMOCAPILLARIES: 1) somatic 2) fenestrated 3) sinusoidal 4) lymphatic 5) bile 	
 47. HORMONE B-CELLS OF PANCREATIC ISLET: 1) VIP-hormone 2) PP-hormone 3) insulin 4) glucagon 5) somatostatin 	
 48. THE MAIN COMPONENTS OF THE PANCREAS: 1) acini 2) duct system 3) exocrine 4) endocrine 5) islets 	
 49. ENDOCRINE CELLS OF THE ISLET OF LANGERHANS: 1) acinar cells 2) myoepithelial 3) epithelial 4) serocytes 5) insulocytes 	
 50. THE CENTRAL ORGANS OF THE ENDOCRINE SYSTEM: 1) thyroid gland 2) hypothalamus 3) hypophisis 4) pineal gland 5) adrenal gland 	

Test task number	No. of response template	Test task number	No. of response template	Test task number	No. of response template
1	1	18	3	35	1, 3, 4
2	5	19	1, 2, 3	36	1, 2, 3, 5
3	1	20	1, 2, 4	37	1
4	1, 2, 3, 4	21	1, 2	38	2

5	3	22	1,5	39	1, 2, 3, 4, 5
6	4	23	2, 3	40	2
7	1, 2	24	1, 2	41	3
8	2	25	1, 2, 3	42	1, 2
9	1	26	1, 2, 3, 4, 5	43	1, 3
10	1, 3, 4	27	2, 3, 4	44	1, 2, 3
11	1	28	2, 3, 4	45	4
12	1,4	29	2, 3, 4	46	3
13	1,5	30	1, 3. 5	47	3
14	1, 2	31	3	48	3, 4
15	4	32	1	49	5
16	2	33	1, 3, 4	50	2, 3, 4
17	5	34	1, 3, 4		

5.1.1. Questions for the discipline exam "Histology, embryology, cytology - histology of the oral cavity"

	Question	Competence code (according to the WPD)
1.	Subject and objectives of the course of histology with cytology and embryology. Significance for medicine.	UC-6, GPC-8, GPC-9
2.	Protoplasm. Cell. Intercellular substance. Cytoplasm. Organelles, inclusions, hyaloplasm. Organelles, classification, structure, meaning. Inclusions, classification, structure, meaning	UC-6, GPC-8, GPC-9
3.	Biological membrane. Cell membrane, structure and significance. Microvilli. Cilia. Intercellular connections	UC-6, GPC-8, GPC-9
4.	Cell nucleus compartments. Chromatin: euchromatin, heterochromatin, differences in appearance and function, chromosomes. Nuclear envelope: structural and functional characteristics	UC-6, GPC-8, GPC-9
5.	Cell cycle: sequence and significance. Mitosis: phases and results	UC-6, GPC-8, GPC-9
6.	Fertilization and Gastrulation: phases and results. The basic germs of embryo and their derivatives. Histogenesis and organogenesis and their results d its results.	UC-6, GPC-8, GPC-9
7.	General morphofunctional characteristics of epithelia. Classification of epithelia. The basement membrane. Intercellular junctions of epithelial cells	UC-6, GPC-8, GPC-9
8.	Classification of glands. Types of secretion. Epithelial regeneration.	UC-6, GPC-8, GPC-9
9.	Classification of connective tissues, criteria for differentiation. Cell composition of the connective tissues proper. Fibroblasts, Macrophages - structural and functional characteristics	UC-6, GPC-8, GPC-9
10.	Adipose cells, structural and functional characteristics.	UC-6, GPC-8, GPC-9
11.	Mast cells, Plasma cells, Adventitial cells - structural and functional characteristics.	UC-6, GPC-8, GPC-9
1.	General structural and functional characteristics of blood. General characteristics of blood cells. Red blood cells: morphological and functional characteristics, structural variants, life span. Platelets: morphological and functional characteristics, life span.	UC-6, GPC-8, GPC-9
2.	White blood cells: classification, morphological and functional characteristics of varieties, life span. A complete blood count (CBC). Blood plasma.	UC-6, GPC-8, GPC-9
3.	Reticular tissue: morphological and functional characteristics, localization in	UC-6, GPC-8,

	the human body	GPC-9
4.	General concept and classification of cartilage tissue. Differentiation of the concepts " cartilage tissue" and " cartilage".	UC-6, GPC-8, GPC-9
5.	General characteristics and features of hyaline, elastic and fibrous cartilage. Origin, composition and role of intercellular substance of cartilage tissue. Features of the structure of mature and young cartilage tissue. Structure and function of the perichondrium. Growth and regeneration of cartilage.	UC-6, GPC-8, GPC-9
6.	General concept and classification of bone tissue. Differentiation of the concepts "bone tissue" and "bone".	UC-6, GPC-8, GPC-9
7.	General characteristics and features of lamellar and nonlamellar bone tissue. Bone cells, their varieties and origin. The structure and functions of osteoblasts and osteocytes. Features of the structure and function of osteoclast. The concept of osteon. Origin, composition and role of extracellular matix of the bone tissue. Structure and function of the periostium	UC-6, GPC-8, GPC-9
8.	General properties of muscle tissues. Differentiation of the concepts of "muscle tissue" and "muscle".	UC-6, GPC-8, GPC-9
9.	Classification of muscle tissue. The structure of striated muscle fiber. The concept of symplast. Structural organization of the sarcomere. The structure of cardiac muscle tissue. Structural features of a typical cardiomyocyte	UC-6, GPC-8, GPC-9
10.	Features of the structure and function of smooth muscle tissue. Structural features of a smooth myocyte.	UC-6, GPC-8, GPC-9
11.	The ability to regenerate different types of muscle tissue	UC-6, GPC-8, GPC-9
12.	Structural elements of nervous tissue. Fundamental features of the structure and function of nerve cells. Classification of neurons. Neuroglia cells, their classification and functions	UC-6, GPC-8, GPC-9
13.	The tissue elements of the peripheral nervous system. Origination of the peripheral nervous system formations in embryogenesis.	UC-6, GPC-8, GPC-9
14.	Nerves: organic composition. The tissue elements of the nerve trunk. Functional types of nerve fibers. Connective tissue stroma of the nerves.	UC-6, GPC-8, GPC-9
15.		UC-6, GPC-8, GPC-9
16.	Ability of the peripheral nervous system elements for regeneration	UC-6, GPC-8, GPC-9
17.	The spinal cord. Gray matter: tissue elements, types of neurons. White matter. The meninges. Regeneration	UC-6, GPC-8, GPC-9
18.	The cerebellar cortex. Gray and white matter. Cortex: layers, tissue elements	UC-6, GPC-8, GPC-9
19.	Sense organs. Classification	UC-6, GPC-8, GPC-9
20.	Eye. Histophysiological characteristics of the diopter and accommodation apparatus of the eye. Iris. Outer (fibrous) membrane of the eye. Features of the structure and function of the sclera and cornea of the eye. Choroid of the eye. Features of the structure and function. Retina. Histophysiology of light perception. Visual pigments. Neural organization of the retina	UC-6, GPC-8, GPC-9
21.	The organ of hearing. Cellular composition and characteristic structures. The walls of the membranous labyrinth, basilar membrane, vascular plate, spiral organ. Histophysiology of sound perception. Innervation	UC-6, GPC-8, GPC-9
22.	General classification of vessels. Features of the structure and functioning of different types of blood vessels. Innervation. Features of the structure of the lymphatic vessels	UC-6, GPC-8, GPC-9
23.	Vessels of the microcirculatory bed, their role in the blood supply to organs. Classification and histophysiological features of hemocapillaries and types	UC-6, GPC-8, GPC-9

	of arterio-venular anastomoses. Features of their structure and meaning.	
	Endothelium of blood vessels, its structural and functional properties	
24.	A heart. Sources of development. Endocardial and epicardial layers.	UC-6, GPC-8,
	Membranes, tissue and cellular composition, fibrous skeleton of the heart.	GPC-9
	Valves. Types of cardiomyocytes. Conductive (generating) system.	
	Endocrine properties of the heart	
25.	Skin. Classification. Structural and functional characteristics of parts and	UC-6, GPC-8,
	layers; features of their structure and blood supply. The cellular composition	GPC-9
	of the epidermis. The structure of the hair root. Skin glands	
26.	Respiratory organs. Airways. Nasal mucosa. Larynx, trachea. The lung.	UC-6, GPC-8,
	Features of the structure of various portions of the bronchial tree. Cellular	GPC-9
	composition of the respiratory epithelium. Characteristics of the structural	
	elements of the alveolar wall. Blood-air barrier. Surfactant	
27.	Organs and tissues of the immune system. Classification of lymphocytes.	UC-6, GPC-8,
	Zones of localization of T-and B-lymphocytes in peripheral lymphoid	GPC-9
	organs. The role of macrophages and other connective tissue cells in	
	immunogenesis. The lymph node. Structure and functional significance.	
	Participation in the formation of T - and B-lymphocytes. Sinuses of the	
	lymph node. Main structural and functional parts and types of lymph nodes.	
	A ring of lymphatic tissue at the entrance of the oropharynx. The structure of	
	the palatine tonsil	
28.	General morphological and functional properties of the endocrine glands.	UC-6, GPC-8,
		GPC-9
29.	Pituitary gland: development and structure. Role in the endocrine system.	UC-6, GPC-8,
	The connection of the pituitary gland with the hypothalamus. Morphological	GPC-9
	and functional characteristics of the cellular composition. Cellular	
	composition. Hormones	
30.	The thyroid gland. Development. Structure: tissue and cellular composition,	UC-6, GPC-8,
	follicular and parafollicular cells. Hormones. Functions of the gland. The	GPC-9
	secretory cycle. Parathyroid glands. Development	
31.	The adrenal glands. Structural and functional features of the parts and zones	UC-6, GPC-8,
	distinguished in the organ. The cellular structure of the cortex and medulla.	GPC-9
	Endocrine function, its regulation	
32.	Tooth structure: parts and tissues. Tooth development: sources and stages	UC-6, GPC-8,
		GPC-9
33.	Tooth tissues. Development of dentin. Histogenesis of enamel	UC-6, GPC-8,
	I	GPC-9
34.	The oral cavity. Embryonic origin.	UC-6, GPC-8,
-		GPC-9
35.	Language: structure, features of the dorsal and ventral surfaces.	UC-6, GPC-8,
		GPC-9
36.	Lip: features of the structure of different portions.	UC-6, GPC-8,
	r	GPC-9
37.	Soft and hard palate, gum: tissue and cellular composition	UC-6, GPC-8,
57.	2011 and parate, Sumi assue and contain composition	GPC-9
38.	Types of mucous membranes of the oral cavity. Structural and functional	UC-6, GPC-8,
50.	characteristics and age peculiarities	GPC-9
39.	Alimentary canal. General plan of the wall structure. The sources of	UC-6, GPC-8,
57.	development and histogenetically characteristic of the tunics of the main	GPC-9
		010-9
40	portions	
40.	Esophagus: the structure of the wall, its features throughout the organ and in	UC-6, GPC-8,
41	the area of the esophagus transition to the stomach.	GPC-9
41.	Stomach. General morphofunctional characteristics. Source of development.	UC-6, GPC-8,
	Features of the structure of different portions, in the area of the transition of	GPC-9

	the esophagus to the stomach. Gastric epithelium: structure and function.	
	Cancer of the stomach: types, structure, cellular composition, function.	
	Internal anti-anemic factor	
42.	General signs and features in the structural and functional organization of	UC-6, GPC-8,
	different parts of the intestine	GPC-9
43.	Small intestine wall: tunics, layers, intestinal villi and crypts. Cell	UC-6, GPC-8,
	composition and histophysiology of the intestinal epithelium. Parietal	GPC-9
	digestion and absorption of nutrients. Tissue and cellular composition.	
	Peyer's patches	
44.	Large intestine: tunics, their tissue and cellular characteristics. The	UC-6, GPC-8,
	characteristic features of the structure of the colon	GPC-9
45.	Appendix. Tunics and layers. Their tissue and cellular characteristics. The	UC-6, GPC-8,
	specificity of the structure and significance of the organ	GPC-9
46.	Morphological classification of exocrine glands. Salivary glands. Large	UC-6, GPC-8,
	salivary glands. The principles of the structure. The similarity and structural	GPC-9
	features of various salivary glands. Role in the body. Histophysiological	
	characteristics of the cellular composition of the terminal sections and	
	excretory ducts	
47.	Pancreas. General plan of the structure. Exocrine part: acinus, excretory	UC-6, GPC-8,
	ducts, enzymes. Endocrine part: histophysiological characteristics of the	GPC-9
	islets of Langerhans, hormones. The functions and importance of the organ	
48.	Morphological classification of exocrine glands. Liver. The principles of the	UC-6, GPC-8,
	structure. The similarity and structural features of various liver.	GPC-9
	Histophysiological characteristics of the cellular composition of the terminal	
	sections and excretory ducts	
49.	Gallbladder. General plan of the structure. The functions and importance of	UC-6, GPC-8,
	the organ	GPC-9

5.1.2. Questions for the credit in the discipline (not included in the curriculum)

5.1.3. The subject of term papers (not included in the curriculum)

5.1.4. Histological preparations by topics/sections of the discipline "Histology, embryology, cytology - histology of the oral cavity" (UC-6, GPC-8, GPC-9)

- 1. Preparation 41. The latest gastrula
- 2. Preparation 24. Blood smear
- 3. Preparation 60. Loose connective tissue
- 4. Preparation 58. Dense regular connective tissue (transection of tendon)
- 5. Preparation 65. Hyaline cartilage
- 6. Preparation 8. Elastic cartilage
- 7. Preparation 68. Lamellar bone tissue
- 8. Preparation 69. Intramembranous bone formation
- 9. Preparation **70. Endochondral bone formation**
- 10. Preparation 72. Skeletal muscle tissue
- 11. Preparation 73. Cardiac muscle tissue
- 12. Preparation 80. Nerve trunk
- 13. Preparation 114. Dorsal root ganglion (or Spinal ganglion)
- 14. Preparation 115. Spinal cord
- 15. Preparation **117. Cerebellar cortex**
- 16. Preparation **119. Cornea**
- 17. Preparation 121. Posterior wall of the eyeball
- 18. Preparation 123. Organ of Corti
- 19. Preparation 100. Microcirculatory bed
- 20. Preparation 101. Muscular artery

- 21. Preparation 102. Muscular vein
- 22. Preparation 106. Heart wall
- 23. Preparation 124. Thick skin
- 24. Preparation **125. Thin skin**
- 25. Preparation 156. Trachea
- 26. Preparation 157. Pulmonary tissue
- 27. Preparation 108. Lymph node
- 28. Preparation 131. Palatine tonsil
- 29. Preparation 159. Pituitary gland (Hypophysis)
- 30. Preparation 160. Thyroid gland
- 31. Preparation 163. Suprarenal gland (Adrenal gland)
- 32. Preparation 133A. Longitudinal section of a decalcified tooth
- 33. Preparation 134. Tooth development early stage
- 34. Preparation 135. Tooth development late stage
- 35. Preparation 127. Lip (sagittal section)
- 36. Preparation 185. Gum (or Gingiva)
- 37. Preparation 128. Tongue (sagittal section of the anterior part)
- 38. Preparation 183. Hard palate
- 39. Preparation **184. Soft palate**
- 40. Preparation **136. Esophagus**
- 41. Preparation 138. Stomach (fundic region)
- 42. Preparation 141. Duodenum
- 43. Preparation 143. Jejunum
- 44. Preparation 144. Large intestine
- 45. Preparation 145. Appendix
- 46. Preparation 146. Parotid gland
- 47. Preparation 147. Submandibular gland
- 48. Preparation 148. Pancreas
- 49. Preparation 150. Human liver
- 50. Preparation 149. Gallbladder

5.1.5. Electron microphotographs of histological structures by topics/sections of the discipline "Histology, embryology, cytology - histology of the oral cavity" (UC-6, GPC-8, GPC-9)

1.	Cell membrane and a glycocalyx (electron micrograph x 200,000)
2.	Electron micrograph of agranular (or smooth) endoplasmic reticulum (1) and granular (or rough)
	endoplasmic reticulum (2)
2	Electron micrograph (x 200,000) of a mitochondrion (1) with the cristae (C)
3.	2 – granular (or rough) endoplasmic reticulum
4.	Lysosomes (A – electron micrograph x 27,000; B – electron micrograph x 60,000)
5.	Golgi apparatus(electron micrograph x 55,000)
6.	Microtubules in longitudinal profile
7.	Parent and daughter centrioles in a fibroblast (electron micrograph x 90,000)
8.	Cytoplasmic inclusions and organelles of a hepatocyte (electron micrograph x 17000)
	Intercellular junctions
9.	A – Occluding (1) and anchoring (2,3) intercellular junctions (electron micrograph x 95,000)
9.	B – Gap junction, or nexus or electrical synapse, related to communicating junctions
	(electron micrograph x 80,000)
10.	Microvilli with glycocalyx on the apical surface of an absorptive cell
	(electron micrograph x 100,000)
	Cilia of epithelial cell
11.	A. Longitudinal section of the apical part of a cell (electron micrograph x 36,000)
	B. Cross sections of cilia (electron micrograph x 88,000)
12	Numerous pinocytotic vesicles (arrows) withing the cytoplasm of simple squamouse epithelium
12.	(endothelium) of a blood vessel (electron micrograph x 60,000)

	Active (phagocytic) macrophage obtained from the peritoneum of a rat which had previously been
13.	injected with latex particles; a number of particles have been engulfed by the cell (electron micrograph
	x 11,600)
14.	Cell nucleus (electron micrograph x 16,762)
5.	Nuclear (or fibrous) laminaof an ovocyte(scanning electron micrograph x16,762)
6.	Metaphase of mitosis in mammary gland cell (electron micrograph x 15,000)
-	Telophase of mitosis in a spermatogonium demonstrating the forming midbody or cytokinesis
7.	(arrowhead). Electron micrograph.
	Spermatozoon
18.	a). Head (longitudinal section, electron micrograph x 14,000)
	b) Neck, middle piece and principal piece (longitudinal section, electron micrograph x 17,000)
9.	c) Middle piece (cross section, electron micrograph x 48,000)Primordial ovarian follicle (electron micrograph x 6,200)
9. 20.	Fertilization (scanning electron micrograph x 5,700)
	Numerous pinocytotic vesicles (arrows) withing the cytoplasm of the simple squamouse epithelium
1.	(endothelium) of a blood vessel (electron micrograph x60,000)
	Simple columnar epithelium (absorptive cells and goblet cell in the intestinal epithelium).
2.	Electron micrograph x6,0000
	Pseudostratified (respiratory) epithelium
23.	A. Three main cell types of the respiratory epithelium (electron micrograph x 1,800)
	B. Luminal surface of the trachea (scanning electron micrograph x 1,200)
	Active (phagocytic) macrophage obtained from the peritoneum of a rat which had previously been
24.	injected with latex particles; a number of particles have been engulfed by the cell (electron micrograph
	x11,600)
25.	Fibroblast (electron micrograph x12,000)
6.	Mast cell (electron micrograph x10,000)
7.	Plasma cell (electron micrograph x10,000)
	Adipocytes (fat cells)
28.	a. Adipocytes of white fat (unilocular fat cells) in various stages of maturation
	b. Adipocyte of brown fat (multilocular fat cell)
	Erythrocytes and thrombocytes of blood (light and electron micrographs)
	a) R – reticulocytes of blood among mature erythrocytes (cresyl blue&eosin x1,200)
.9.	b) Erythrocytes (electron micrograph x16000):c) Thrombocytes among erythrocytes (Giemsa x1,600)
	d) Thrombocytes (electron micrograph x22,500):
30.	Leukocytes of blood (scheme of the ultrastructural organization)
80. 81.	Young chondrocyte (electron micrograph x16,000)
32.	Osteogenic cells (electron micrograph x2,500)
33.	The different functional states of an osteocyte (electron micrograph x25,000)
34.	Electron micrograph of an osteoclast
, <u>4.</u> 35.	Skeletal muscle fiber (electron micrograph x33,000)
,5. 36.	Interrelations between thin and thick myofilaments (electron micrograph x900,000)
	Intercalated disc between cardiac myocytes (electron micrograph x31,000)
38.	Smooth myocyte in cross section (electron micrograph x 34,000)
	Unmyelinated nerve fibers
40.	Myelinated nerve fibers
	A. Splenic sinus and cords of reticular cells (scanning electron micrograph x 4,400)
1.	B. Splenic sinus (scanning electron micrograph x 5,300)
2.	Corneal stroma (electron micrograph x 16,700)
-•	Photoreceptor cells of the retina
13.	a. Portion of the inner and outer segments of rod-cell of the retina (electron micrograph x 32,000)
	b. Portion of the inner and outer segments of cone-cell of the retina (electron micrograph x 32,000)
	Hair cells of the organ of Corti
14.	A. Stereocilia on the apical surfaces of the cochlear hair cells (scanning electrone micrograph x 3,250)
	B. Outer hair cells (transmission electron micrograph x 6,300)
45.	Comatic or continuous hemocapillary (electron micrograph x 12,000)
46.	Pericytes on the outer surface of hemocapillary (scanning electrone micrograph x 5,000)
	Sinusoidal capillary of the liver (electron micrograph)

48.	Thin skin (electron micrograph x 8,000)
	Stratum spinosum and stratum granulosum of the thin skin
49.	a. Stratum spinosum and stratum granulosum (electron micrograph x 15,000)
	b. Stratum spinosum (electron micrograph x 58,000)
	Respiratory epithelium
50.	A. Three main cell types of the respiratory epithelium (electron micrograph x 1,800)
	B. Luminal surface of the trachea (scanning electron micrograph x 1,200)
51.	Air-blood barrier (electron micrograph x 33,000)
52.	Type II pneumocyte protruding into alveolar lumen (electron micrograph x 30,000)
53.	Hassall's corpuscle (electron micrograph x 5000)
54.	A. Splenic sinus and cords of reticular cells (scanning electron micrograph x 4,400)
54.	B. Splenic sinus (scanning electron micrograph x 5,300)
55.	Thyroid follicle (electron micrograph x 6,800)
	Odontoblast and dentin in the developing tooth
56.	A. Odontoblast layer is identified by a brace; dentinal tubules are indicated by arrows (electron
30.	micrograph x 3,416)
	B. Cytoplasmic process of a young odontoblast (electron micrograph x 34,000)
57.	Structure of young enamel (electron micrograph x 60,000
58.	Taste bud. (Diagram) Electron micrograph. × 17500
59.	Surface-lining cell from the body of a stomach (electron micrograph x 11632)
60.	Chief cell withing a fundic gland of stomach (electron micrograph x 11837)
61.	Parietal cell withing a fundic gland of stomach (electron micrograph x 9600)
62.	Mucous neck cell withing a fundic gland of stomach (electron micrograph x 11000)
63.	Small intestine enterocytes A. (Electronic micrograph x 4540) B. (Electronic micrograph x 22000)
64.	Part of the pancreatic acinus (Electronic micrograph x 8500)
65.	Human liver tissue (electron micrograph)
66.	Gallbladder epithelium (electron micrograph x 29,000)
	Bile and sinusoidal capillaries of a liver (electron micrograph)
	A. Low-power scanning electron micrograph from a liver showing a sinusoid (asterisk) and bile
67.	canaliculi between hepatocytes (arrows).
	B. High-power scanning electron micrograph from a liver showing numerous microvilli within the
	bile canaliculus (arrow).

6. CRITERIA FOR EVALUATING LEARNING OUTCOMES

Learning outcomes	Assessment of competence developed				
	unsatisfactory	satisfactory	good	excellent	
Completeness of knowledge	The level of knowledge is below the minimum requirements. There were bad mistakes	The minimum acceptable level of knowledge. A lot of light mistakes were made	The level of knowledge in the volume corresponding to the training program. A few light mistakes were made	The level of knowledge in the volume corresponding to the training program, without errors	
Availability of skills	Basic skills are not demonstrated when solving standard tasks. There were bad mistakes	Basic skills are demonstrated. Typical problems with light mistakes have been solved. All tasks have been completed, but not in full.	All basic skills are demonstrated. All the main tasks have been solved with light mistakes. All tasks have been completed, in full, but some of them with shortcomings	All the basic skills were demonstrated, all the main tasks were solved with some minor shortcomings, all the tasks were completed in full	

Learning outcomes	Assessment of competence developed				
	unsatisfactory	satisfactory	good	excellent	
Availability of skills (possession of experience)	Basic skills are not demonstrated when solving standard tasks. There were bad mistakes	There is a minimal set of skills for solving standard tasks with some shortcomings	Basic skills in solving standard tasks with some shortcomings are demonstrated	Skills in solving non-standard tasks without mistakes and shortcomings are demonstrated	
Characteristics of competence formation*	The competence is not fully formed. The available knowledge and skills are not enough to solve professional tasks. Repeated training is required	The formation of competence meets the minimum requirements. The available knowledge and abilities are generally sufficient to solve professional tasks, but additional practice is required for most practical tasks	The formation of competence generally meets the requirements, but there are shortcomings. The available knowledge, skills and motivation are generally sufficient to solve professional tasks, but additional practice is required for some professional tasks	The formation of competence fully meets the requirements. The available knowledge, skills and motivation are fully sufficient to solve complex professional tasks	
The level of competence formation*	Low	Below average	Intermediate	High	

For testing:

Mark "**5**" (Excellent) - points (100-90%) Mark"**4**" (Good) - points (89-80%) Mark "**3**" (Satisfactory) - points (79-70%) Less than 70% – Unsatisfactory - Mark "**2**"

Developer:

N.V. Blagova PhD, Associate Professor of the Department of Histology with Cytology and Embryology of FGBU VPO PIMU Ministry of Health of Russian Federation